



VII Jornada Nacional de Clínica Virtual

“Prof. Dr. José Baudilio Jardines Méndez in Memoriam”

I Jornada Nacional de Presentación de Casos Clínicos de Ortodoncia y Anatomía Patológica

II Jornada Nacional Científica Estudiantil de Presentación de Casos Clínicos

Anatomía del Tórax

Rolando Dario Rosales Campos

Estudiante de 4^{to} año de Medicina. Universidad de Ciencias Médicas de Santiago de Cuba. Alumno Ayudante de Cirugía General. Correo electrónico:

rolandodario@nauta.cu Orcid: <http://orcid.org/0000-0003-2711-9004>



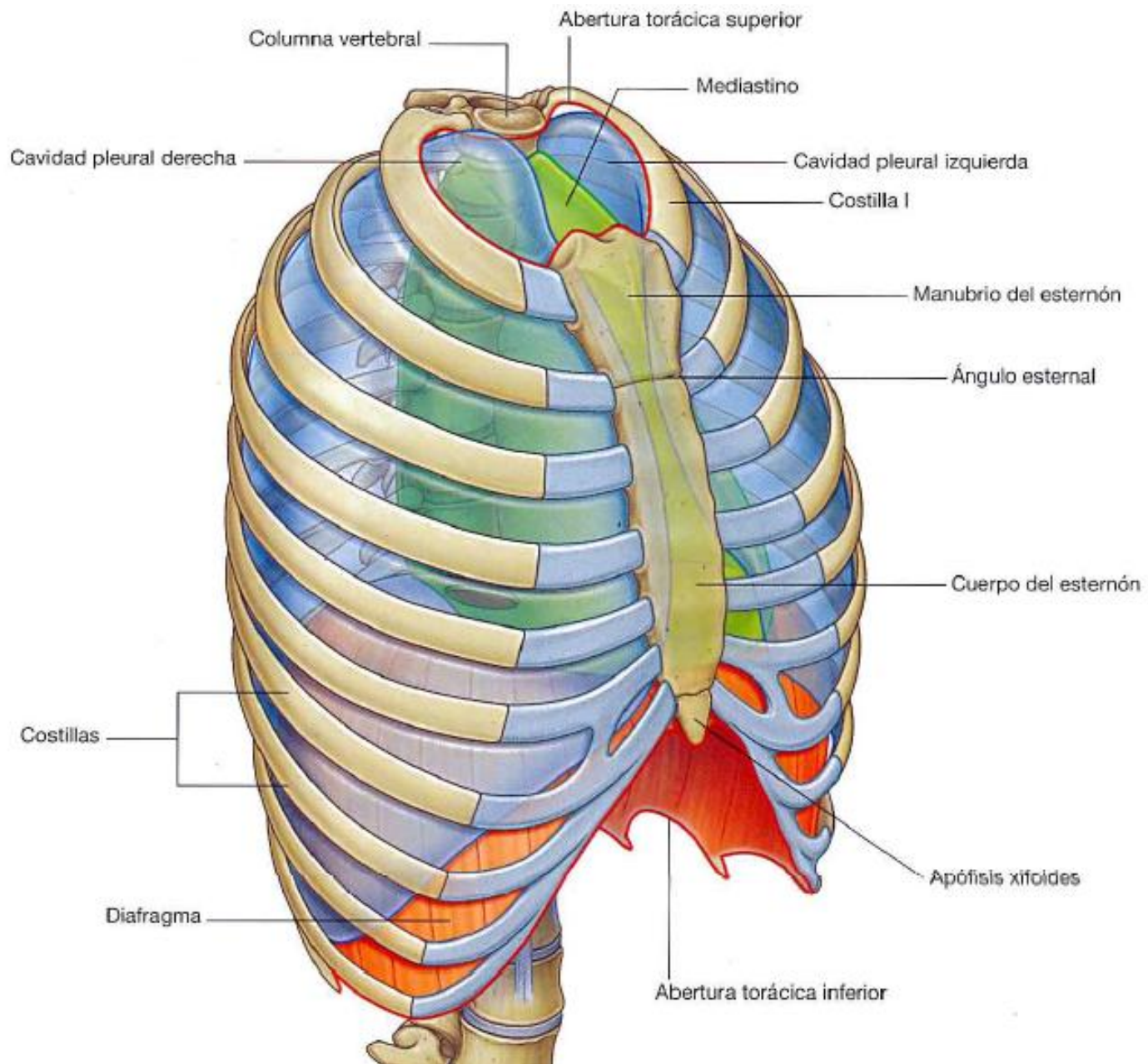

Tórax óseo

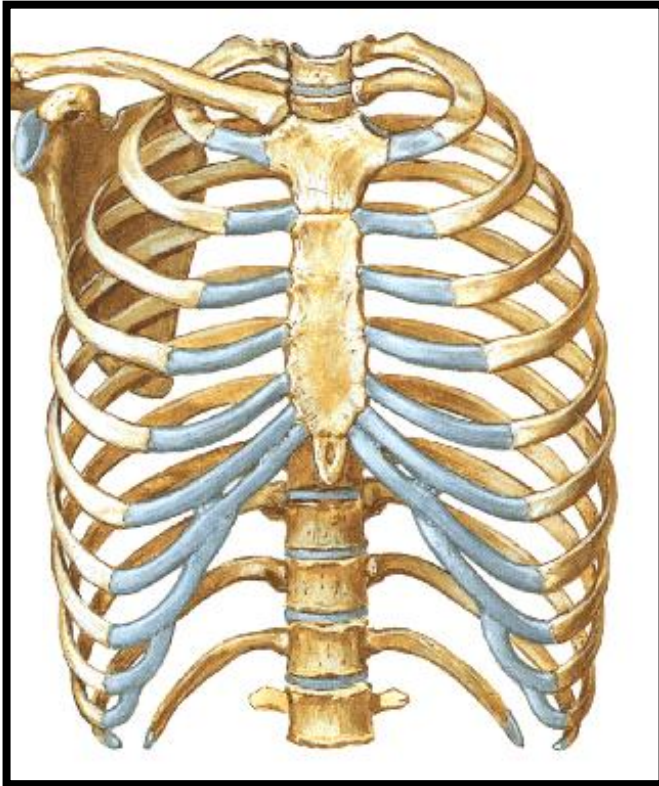

Vista anterior



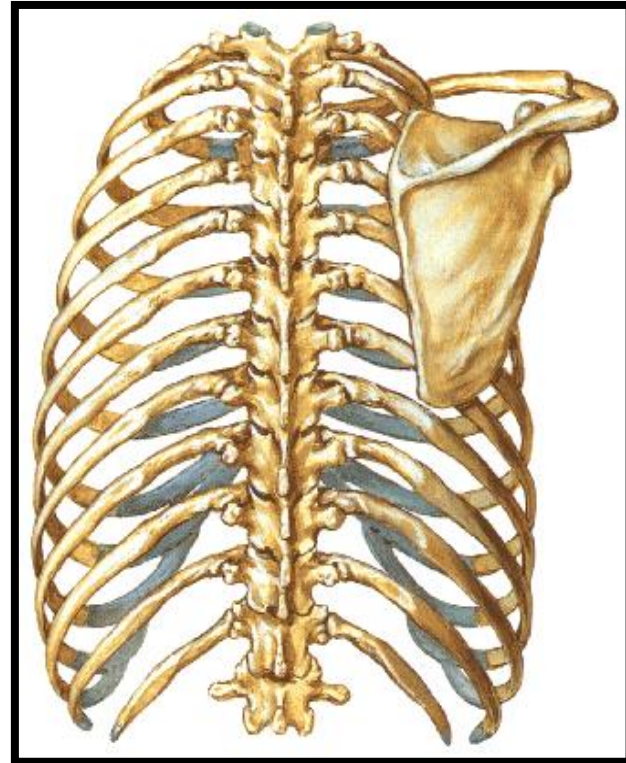

Vista posterior

Vértebras torácicas



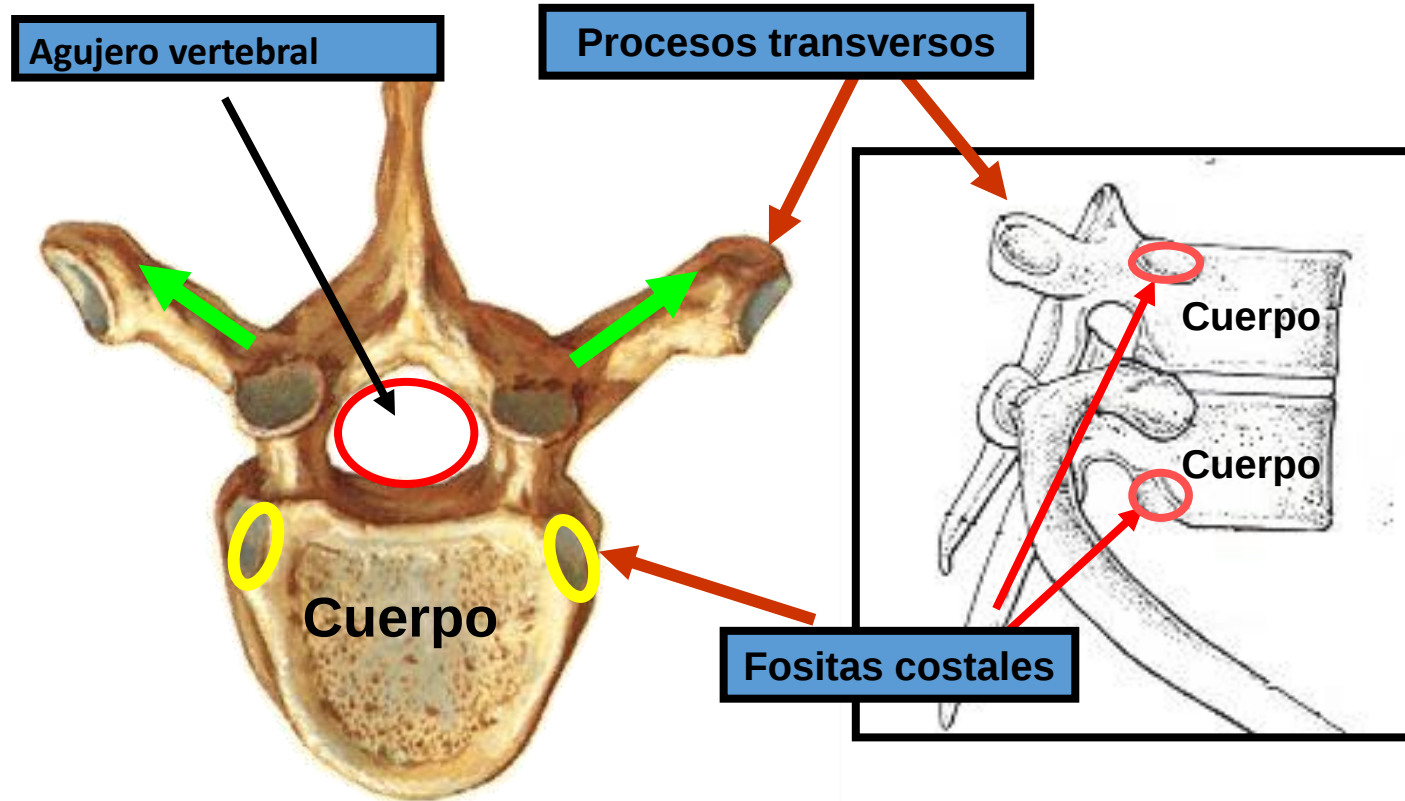

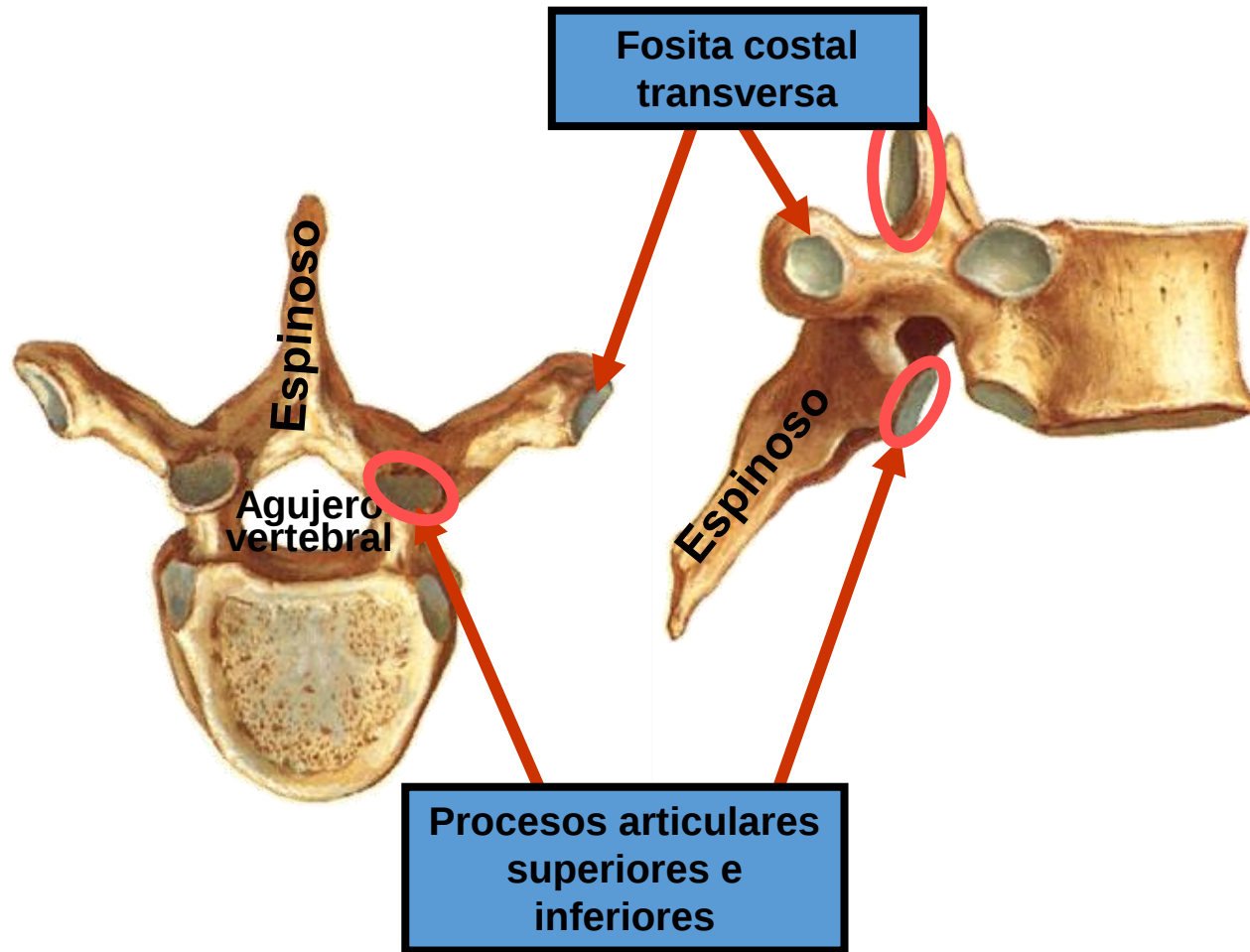

Esternón

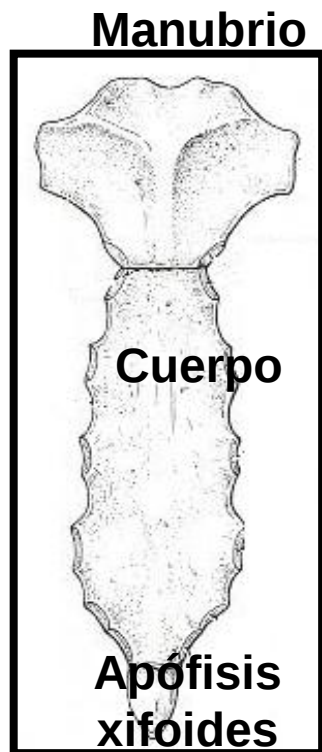

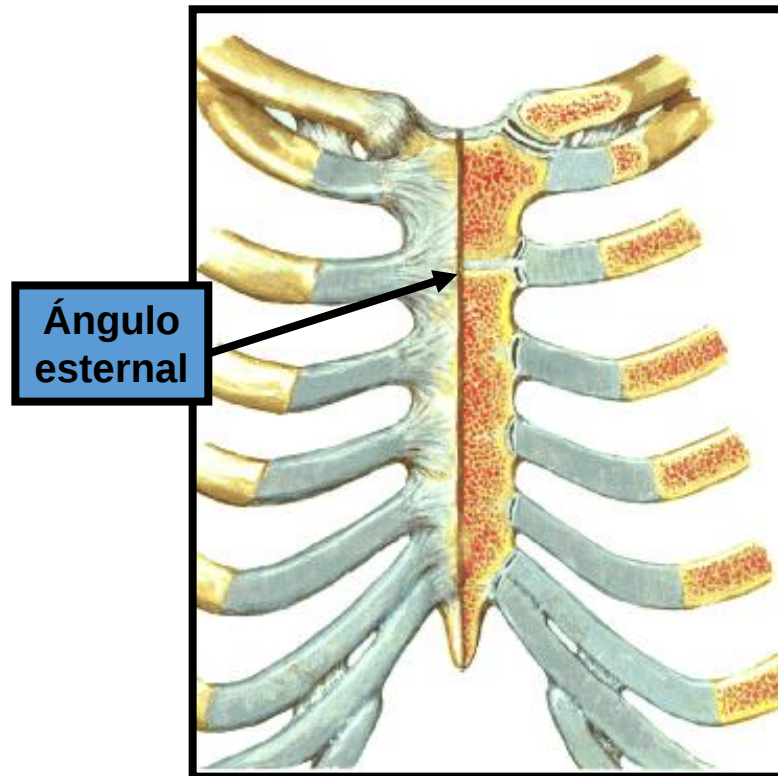

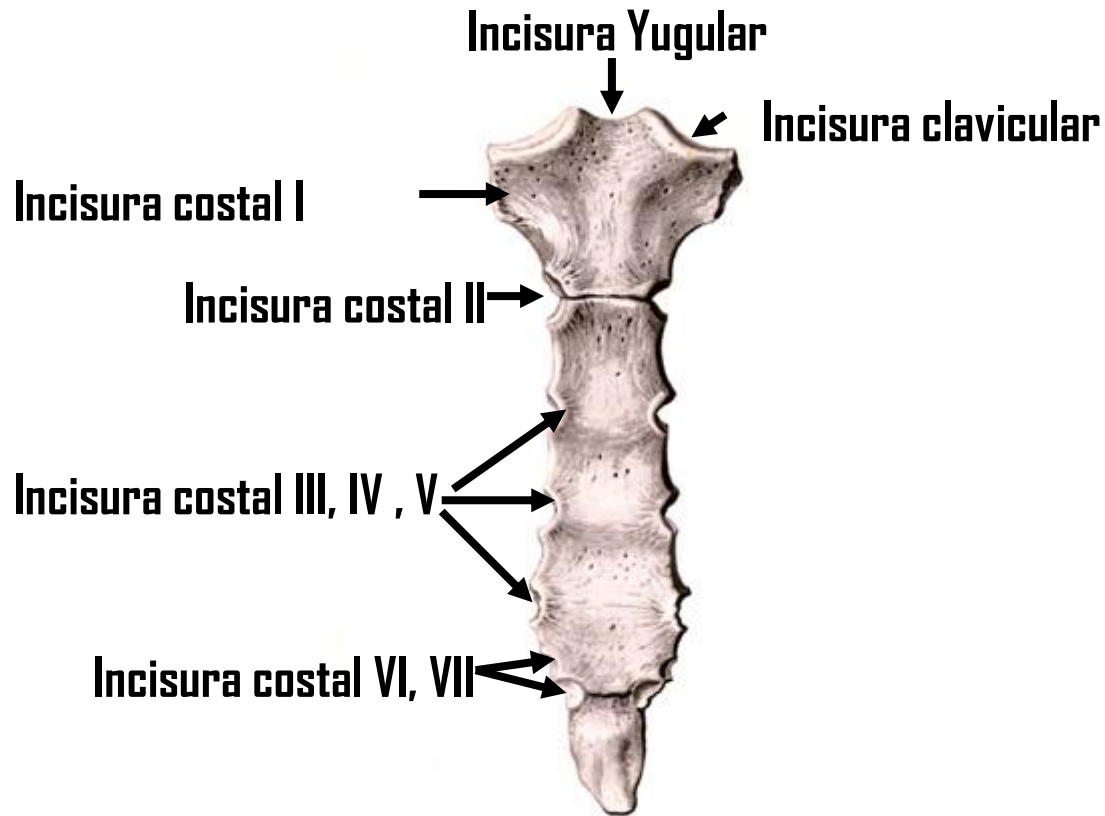

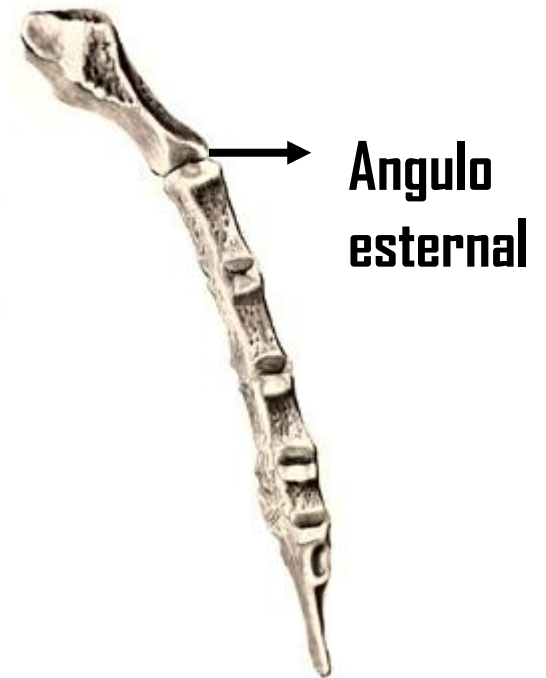

Costillas



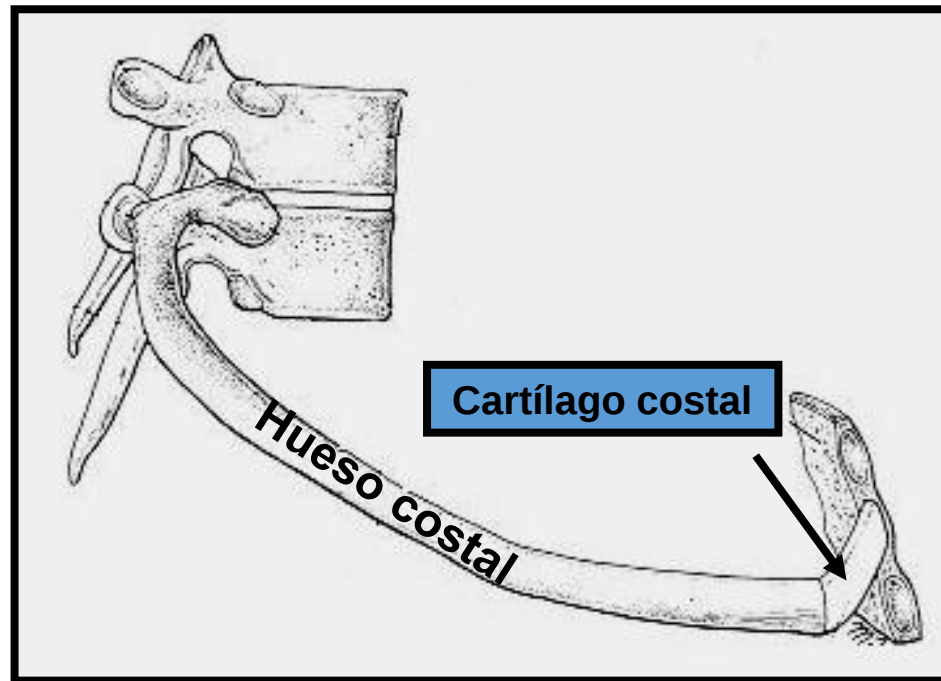

Tipos de costillas





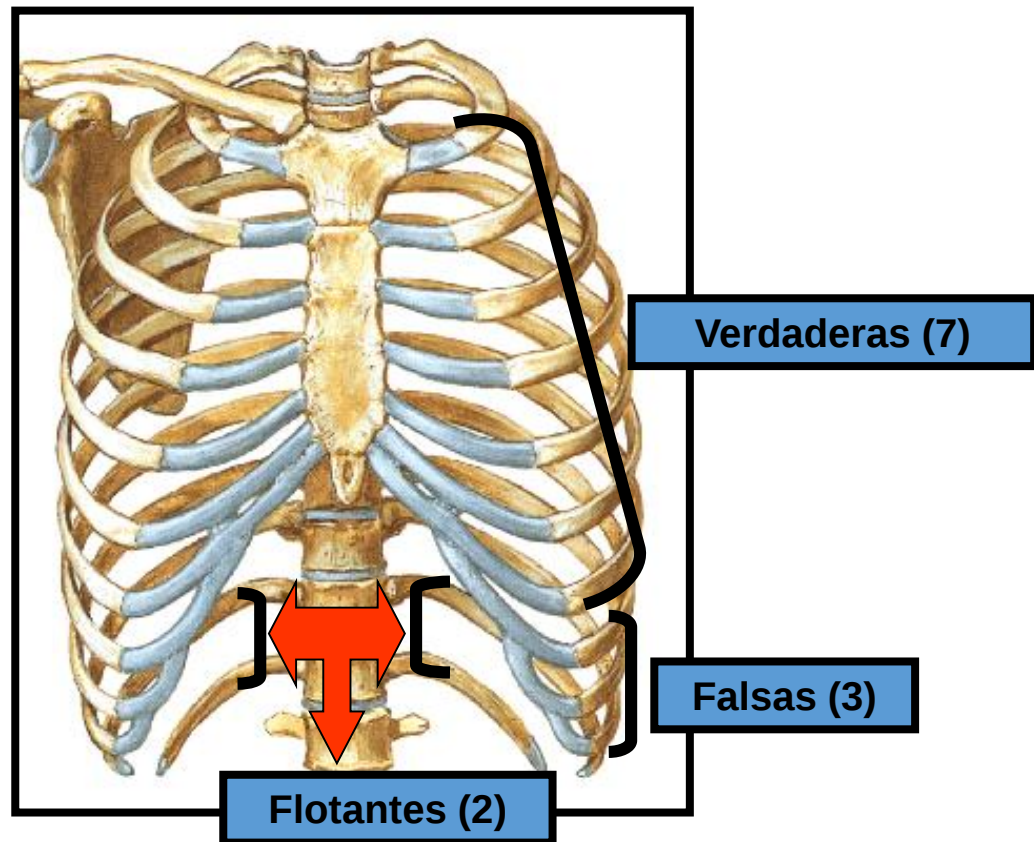

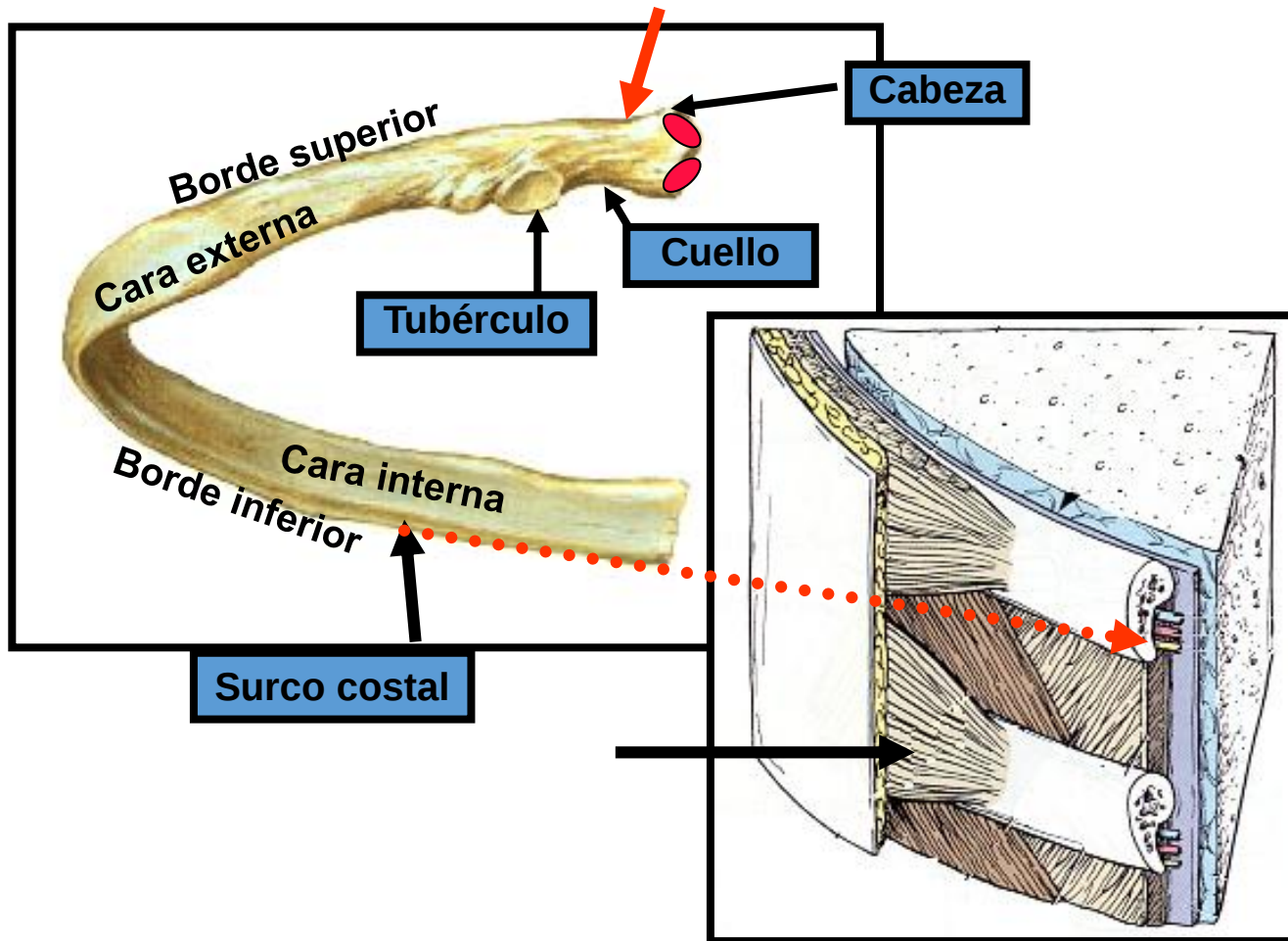

COSTILLAS

TIPO



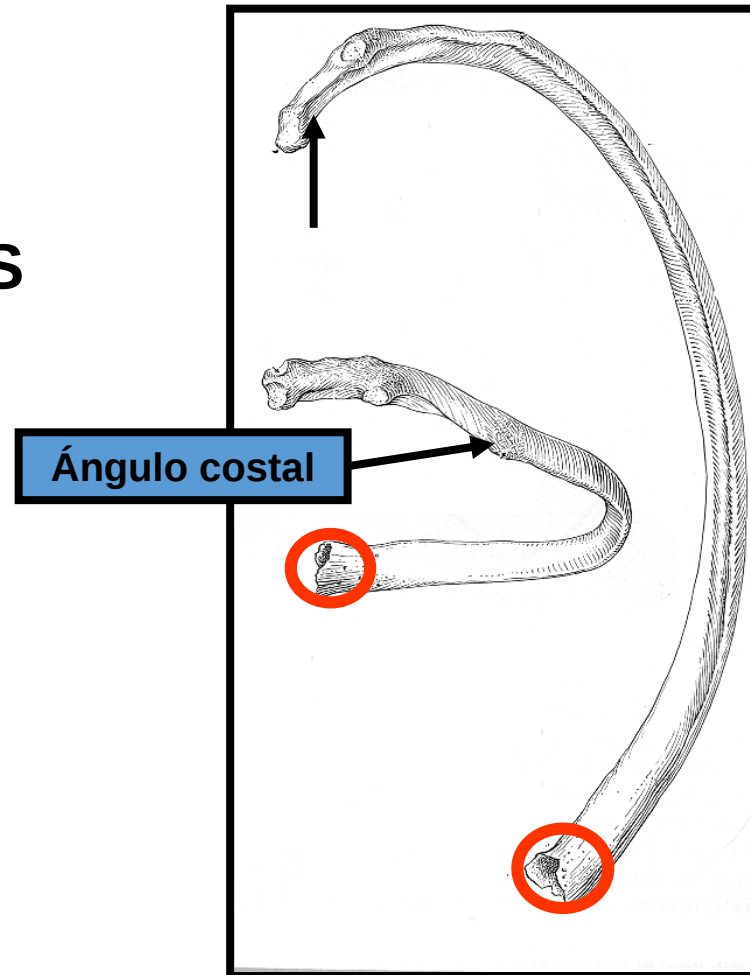

Articulaciones del tórax

1. Articulaciones Esternocostales

2. Articulaciones Costovertebrales

Art. De la cabeza costal

Art. costotransversaria

Articulaciones esternocostales

1ra costilla- Sincondrosis

De la 2da a la 7ma costilla
Sinoviales

De la 8ª a la 10ma
sin-des-mosis por
membrana



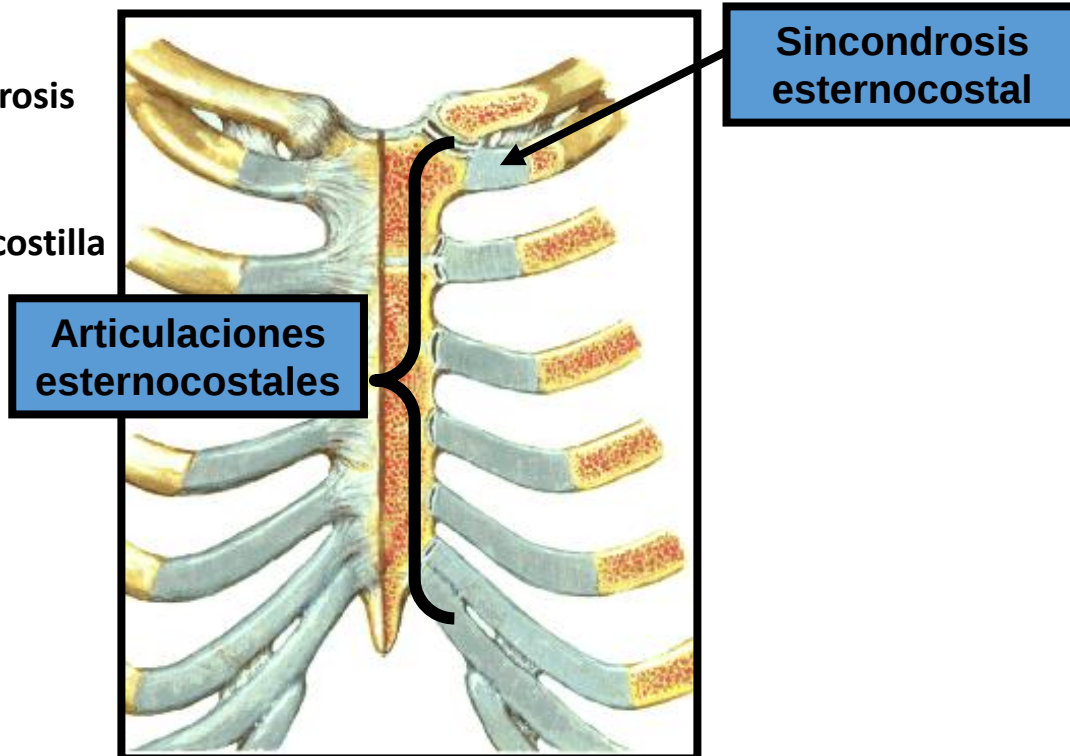

Articulaciones costovertebrales



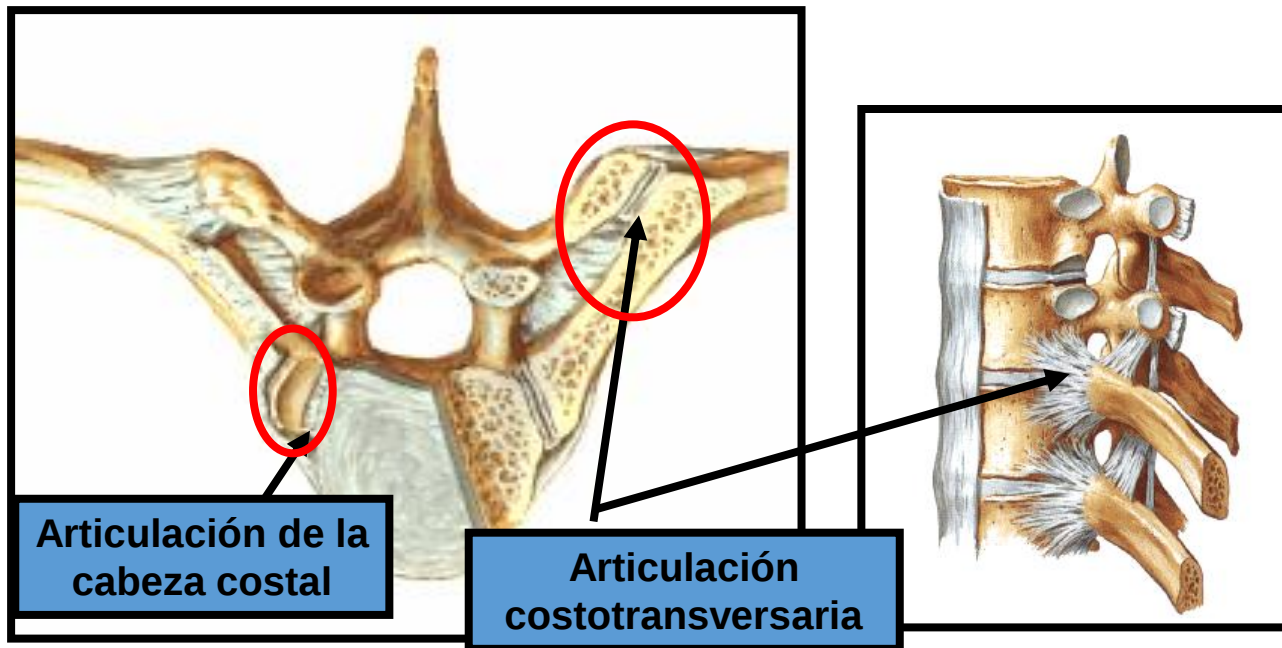

**Ligamentos
costotransversarios**



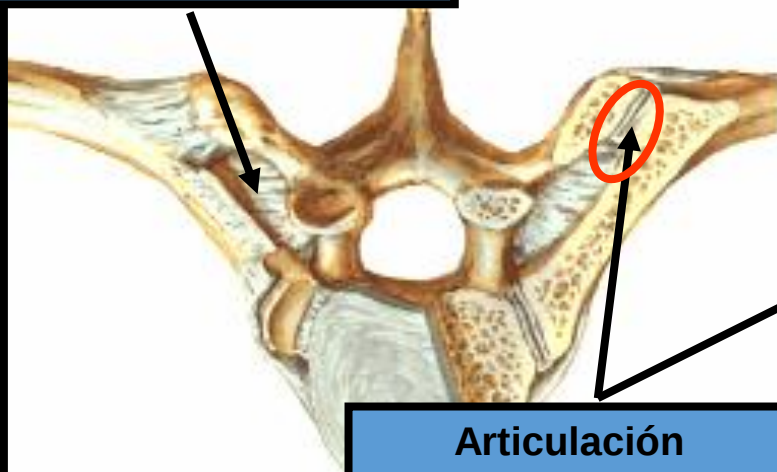

**Articulación
costotransversaria**



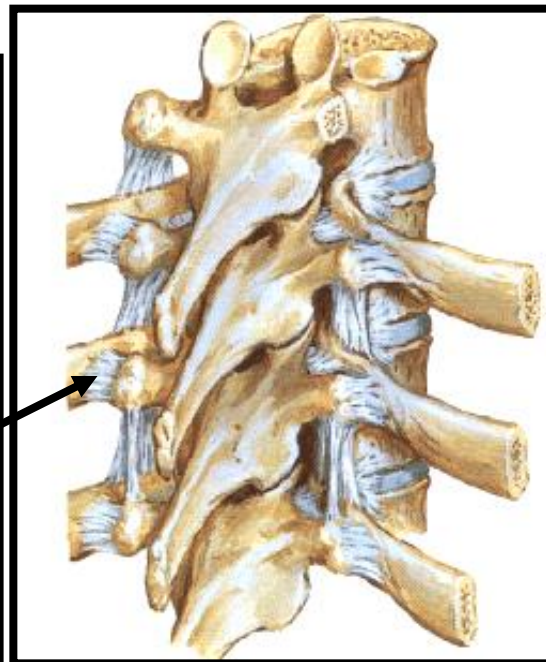

Músculos propios del tórax



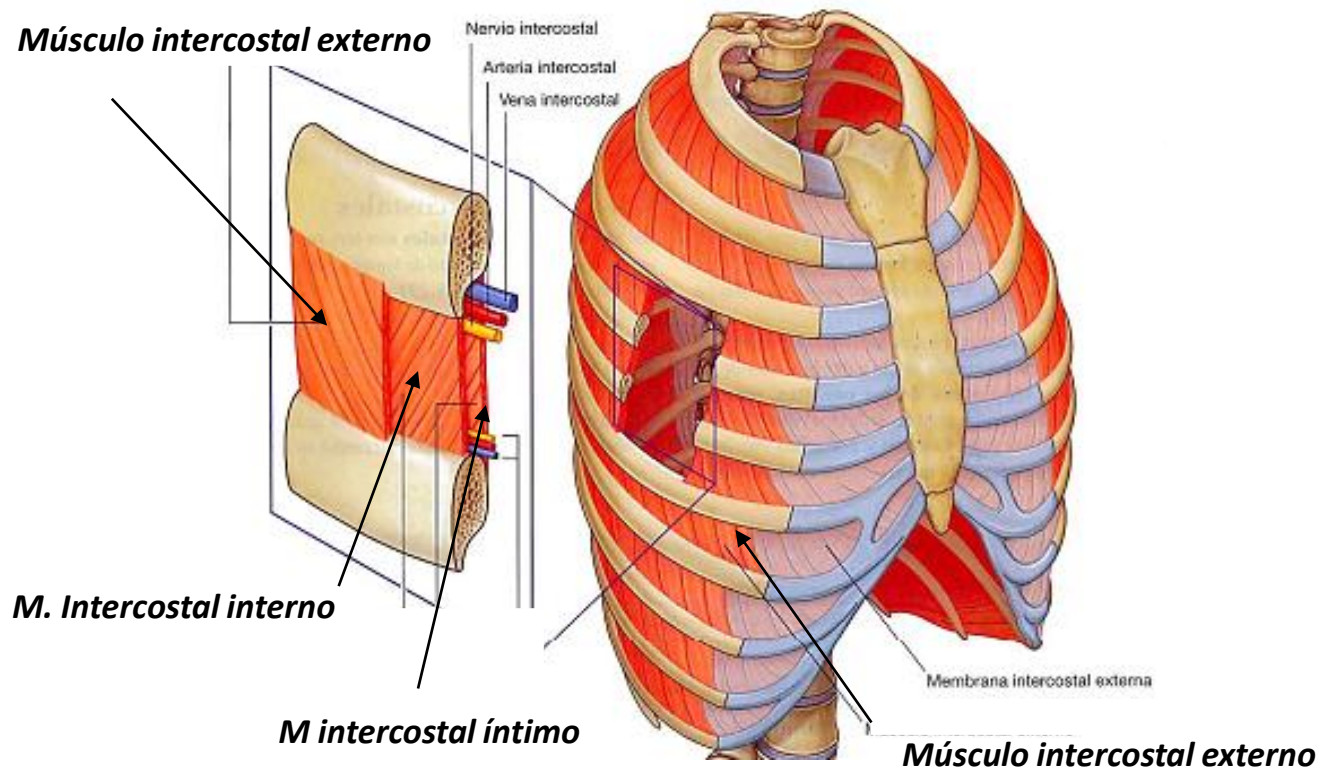

***Músculos
subcostales***



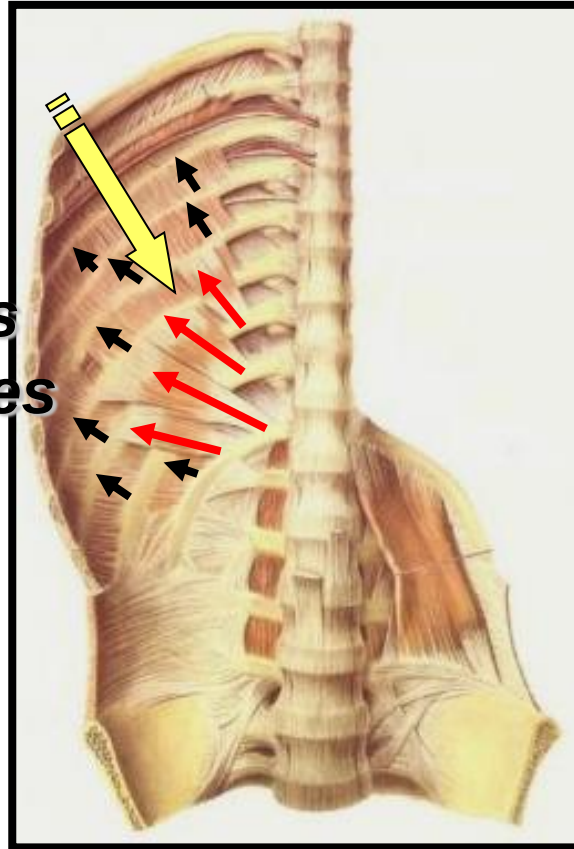

***Depresores o
espiradores***



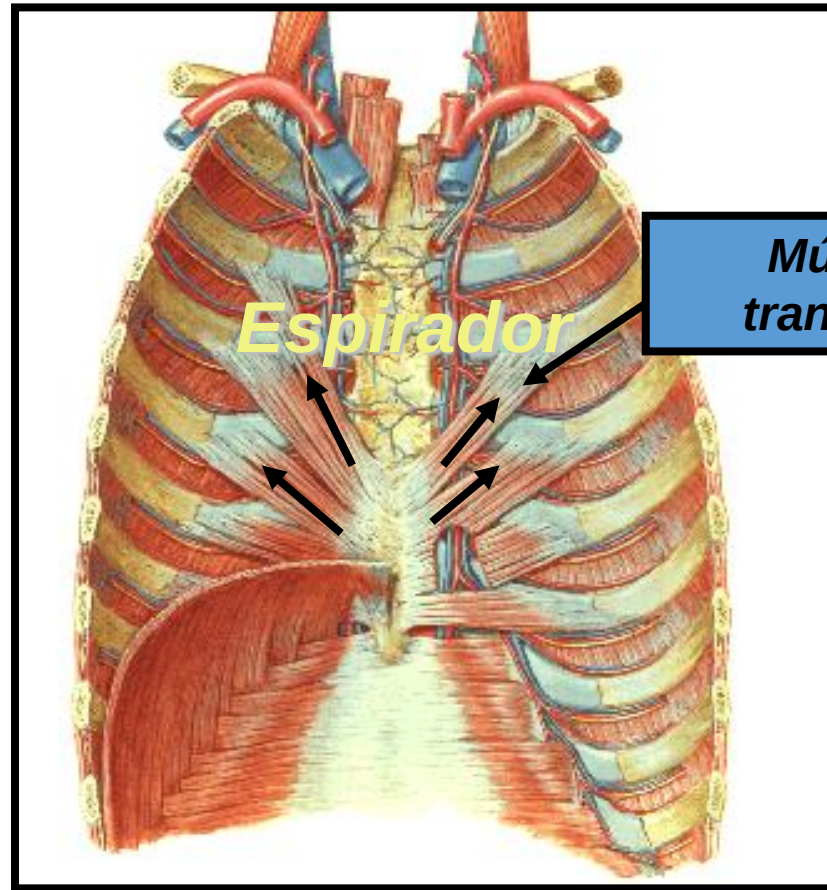

Espirador

*Músculo
transverso*

Diafragma



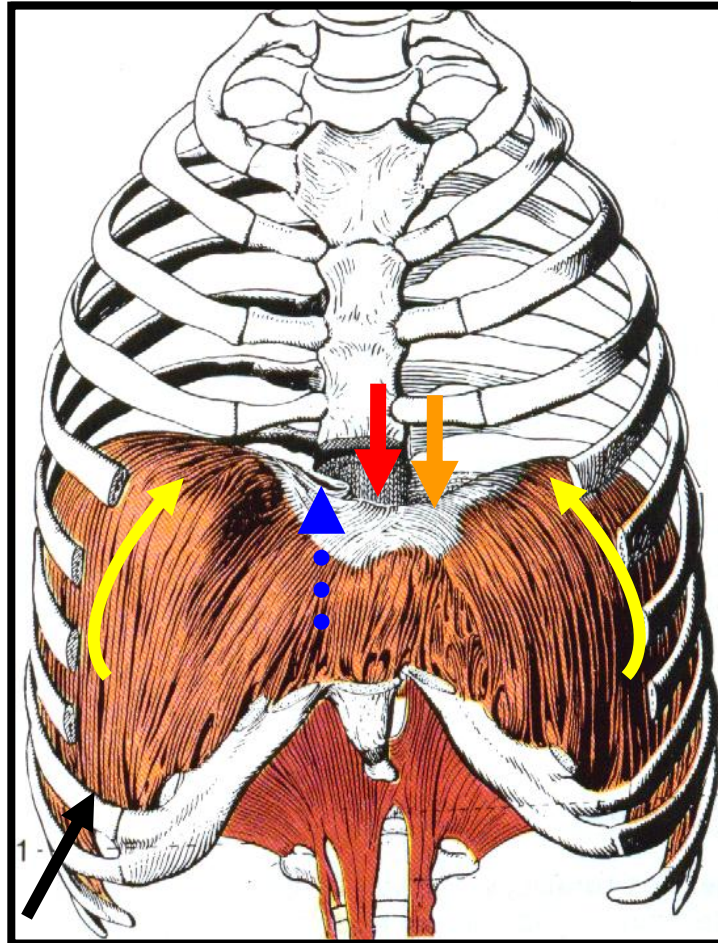

Vista inferior del diafragma



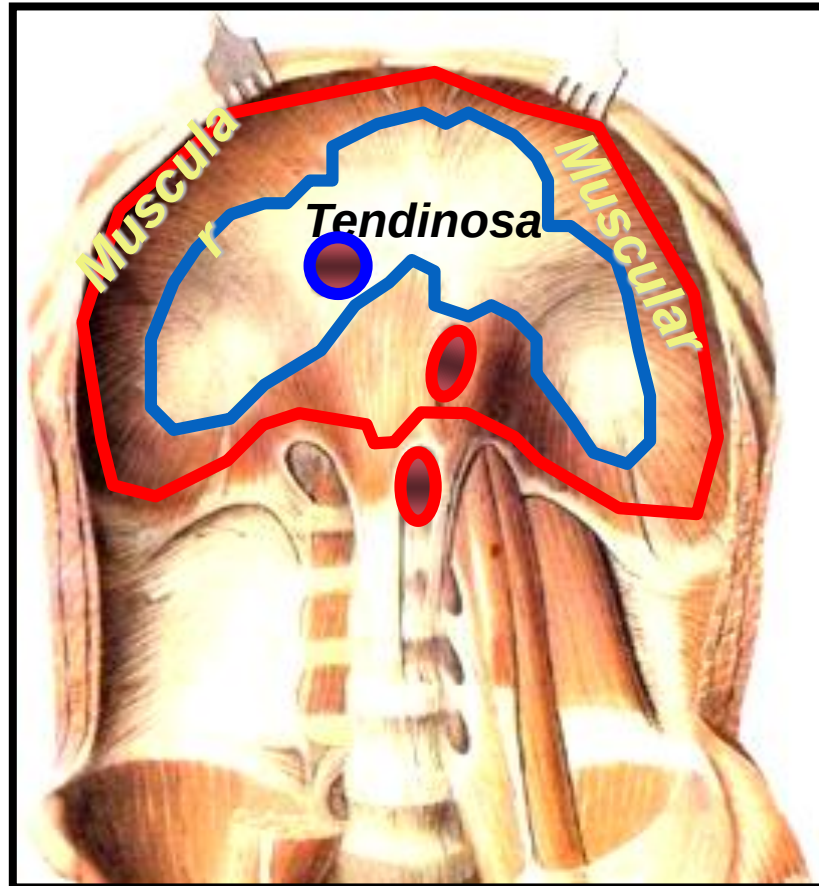

Porciones de la parte muscular del diafragma

